

Sarcoidosis

Systemic non-caseating granulomatous disease.

Patients classically have mediastinal hilar lymphadenopathy.

CXR is abnormal in 90%.

More common in Afrocaribbeans.

20-40% are asymptomatic!

More common in women.

Aetiology unknown.

Cystic Bone Lesions
4% (esp phalanges)

Ca

Hypercalcaemia (10%)



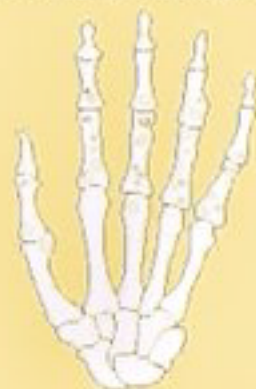

Fever & Malasia

Uveitis & Keratoconjunctivitis sicca (15%)

Parotitis (5%)

Cough & dyspnoea.

Pulmonary fibrosis
"honeycomb lung"
(upper lobe)

Generalised
Lymphadenopathy (30%)

Mediastinal hilar
lymphadenopathy

Hepatosplenomegaly
(12%)

@Sun Bunlorn

Peripheral
neuropathy
"glove & stocking"

Erythema nodosum
(70%)

Ca

Hypercalciuria

Polyarthralgia
(Painful joints esp
knees & ankles)